ECCM Conference

The 2nd International Electronic **Conference on Clinical Medicine**

13-15 November 2024 | Online

MDF

Multidimensional Analysis Of Advanced-Stage Huntington's Disease From Neurocognitive And Psychofunctional **Perspectives With Morphometric Correlations: Case Series**

Esra DEMIR UNAL¹

	¹ Ankara Yıldırım Beyazıt University Medical Faculty Department of Neurology								
Introduction		• (6.50±1.18) and inferior Table . Correlation analyses of neuropsychiatric findings and MRI							
•	Huntington's disease (HD) is a progressive neurodegenerative	 sections(21.65±7.30). A negative correlation was found Neuropsychiatric Scales PDSS QUIP- SAS HDR HA 							
	monogenic disorder, and its multifaceted clinical and radiological	between intercaudate distance and the verbal fluency test (rho=- 0.775). Interca udate $0,559$ $0,345$ 477 $0,274$ $0,28$							
	analysis correlations are not yet understood.	• The Parkinson's disease sleep scale (PDSS) and intercaudate distance were $\begin{pmatrix} 1 & 1 & 1 & 1 \\ 0 & 1 & 1 & 1 $							
•	We aim to evaluate advanced-stage	negatively correlated (rho=-0.559), and a positive correlation was found for the bi-							
	HD patients for multidimensional	frontal distance/caudate distance le Imaging Horn 0,073 0,671 483 0,610 0,57							

scales and correlate this with morphometric-based measurements

clinical deterioration with objective

Materials and Methods:

- Ten advanced-stage HD patients Unified evaluated with the Huntington's Disease Rating Scale (UHDRS) were subjected to psychofunctional assessment for behavioral and neurocognitive decline, total functional capacity (TFC), and functional assessment scale functional (FAS) for determination.
- In the morphometric assessment, • bicaudate ratio (BCR), bi-frontal ratio (BFR), frontal horn area (FHA), frontal horn ratio to intercaudate distance (FH/CC), and caudate volume and caudate volume ratio (CVR) were analyzed and correlated with relevant parameters (Figure).

correlation between the Questionnaire for Impulsive–Compulsive Disorders in Parkinson's Disease-Rating Scale (QUIP-RS), the Hamilton Depression Rating Scale (HDRS), and the Hamilton Anxiety Rating Scale (HAM-A) and frontal horn distance (FHD) (rho=-0.671, rho=0.61 and rho=0.571, respectively). (Table)

(rho=0.559). There was a negative

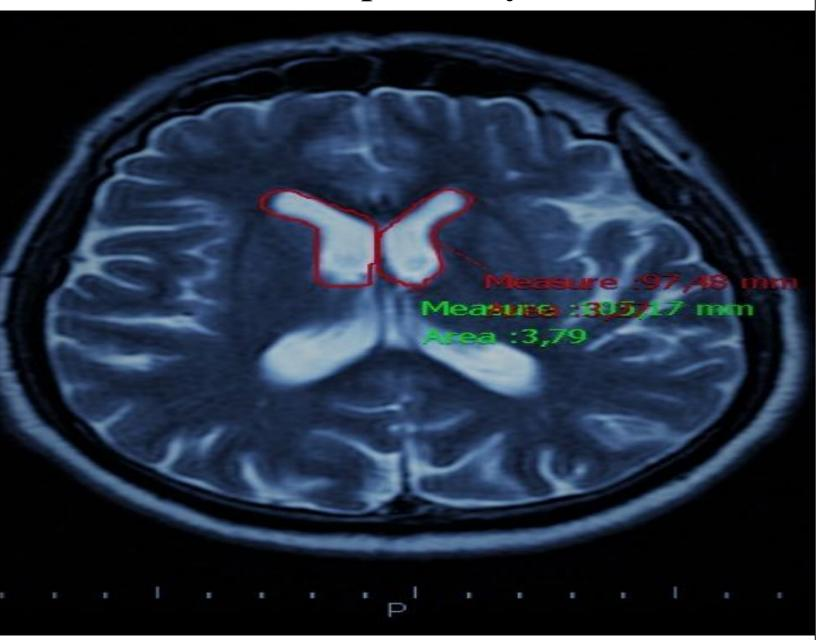

Figure : Morphometric assessment of FHA.

e lution	e (mm)	41	4	7	0,571 p=0, 021	034
	Bifront					
	al	,	098	,	,	,
	Distanc	p=0,0	p=0,78	p=0,59	р=0,	р=0,
	e/	43	7	0	475	476
	Caudat					
	e					
	Dsitanc					
	e					
	Frontal	rho=-	rho=-	rho=0,	rho=	rho=
	Horn	0,152	0,56	401	0,482	0,486
	Area	p=0,6	rho=-	p=0,25	p=0,	р=0,
	(Right,	75	0,622	0	159	154
	mm)		p=0,04 2			
	Frontal	rho=-	rho=-	rho=0,	rho=	rho=
	Horn	0,152	0,622	552	0,268	0,316
	Area	p=0,6	p=0,03	p=0,04	р=0,	р=0,
	Left,	75	5	8	454	374
	mm)					

Morphom Distanc p=0,8 p=0,03 p=0,15 rho= p=0,

etric

Eval

Conclusion

In light of the current findings, caudate atrophy is an important indicator of disability, cognito-functional especially in terms of verbal ability.

Results

- The most frequent functional decline was observed for occupational and financial ability in UHDRS TFC $(5.60 \pm 2.27),$ social/financial engagement, and self-care impairment in the FAS (11.10±3.48).
- Cognitive decline was especially prevalent in quick thinking and responding to stimuli on time and to a sufficient extent. Caudate volume loss was more severe on the right-hand side

HD autosomal dominant **1**S an neurodegenerative disorder caused by an increasing number of cytosine-adenineguanine (CAG) repeats in the huntingtin gene (HTT).

Discussion

- Motor dysfunction (1) and cognitive decline (2) can be effected early in the HD which is compatible with regional brain volumetric losses.
- Also neuropsychiatric alterations have been reported in correlation with a heterogeneous episodic pattern (3).
- The right hemisphere seems to be more vulnerable neurodegenerative to processes, and mood disorders appear to be related explicitly to right frontal lobe degeneration.
- Psychofunctional deterioration may begin years before clinical diagnosis, so HD should be considered in the differential diagnosis of aberrant psychofunctional deterioration in young patients...

References

1. H.D. Mayberg, S.E. Starkstein, C.E. C.E. Peyser, J. Brandt, R.F. Dannals, S.E. Folstein, Paralimbic frontal lobe hypometabolism in depression associated with Huntington's disease. Neurology. 42(9) (1992) 1791-1797. doi: 10.1212/wnl.42.9.1791 2. N. Bechtel, R.I. Scahill, H.D. Rosas, T. Acharya, S.J. van den Bogaard, C. Jauffret, M.J. Say, A. Sturrock, H. Johnson, C.E. Onorato, D.H. Salat, A. Durr, B.R. Leavitt, R.A. Roos, G.B. Landwehrmeyer, D.R. Langbehn, J.C. Stout, S.J. Tabrizi, R. Reilmann, Tapping linked to function and structure in premanifest and symptomatic Huntington disease. Neurology. 75(24) (2010) 2150-2160. doi: 10.1212/WNL.0b013e3182020123

3. J.R. Campodonico, E. Aylward, A.M. Codori, C. Young, L. Krafft, M. Magdalinski, N. Ranen, P.R. Slavney, J. Brand, When does Huntington's disease begin? J Int Neuropsychol Soc. 1998 Sep;4(5):467-73. doi: 10.1017/s1355617798455061