# The 1st International Online Conference on Clinical Reports



19-20 March 2025 | Online

## Colonic Stenting – Alternative to Diversion colostomy in advanced colonic carcinoma.

Dr Sanjeev Kulkarni, Dr Parvesh Jain, Dr Deepak Ganga. Sri Shankara Cancer Hospital and Research Centre, Basavanagudi, Bangalore, INDIA.

### **INTRODUCTION & AIM**

- Self Expanding Metallic Stents (SEMS) are an effective way to relieve malignant colonic obstruction.
- In those with incurable disease, stents may provide palliation and avoidance of surgery and its associated complications.
- Emergent surgery for colonic obstruction has historically had a high mortality rate of 10% to 30%.
- Furthermore, patients with a permanent colostomy have been found to have lower health-related quality of life and increased costs related to a variety of factors, many of which relate to colostomy care.
- Colonic SEMS can also decrease hospital stay and reduce hospital costs compared to emergency surgery.

#### **METHOD**

- We retrospectively evaluated 16 patients with incurable cancer and colonic obstruction consecutively undergoing SEMS placement over last 18 months.
- All patients were diagnosed as having colorectal obstruction due to incurable CRC or extracolonic cancer, confirmed by computed tomography and/or colonoscopy.
- Major complications were events leading to surgical or endoscopic reintervention or requiring admission to the intensive care unit.
- Perforation, stent obstruction, and migration were considered to be major complications.

#### **RESULTS & DISCUSSION**

- During the study period, a total of 16 patients were treated endoscopically by placement of a colonic SEMS who presented with acute colonic obstruction from a tumor.
- Average age of the patient was 61 years, there were 10 male patients and 6 female patients.
- There were 4 patients with rectal cancer, 10 patients with sigmoid and recto-sigmoid growth and 2 patients with anastomotic recurrence at Ileo-colic anastomosis after right hemicolectomy.
- In 2 patients stent could be placed on 2nd attempt after failed 1st attempt.
- We had 2 complications, one patient had stent migration following which stent was retrieved and colostomy was done and another patient had perforation which was managed conservatively.
- Average survival after stenting was less than 6 months.

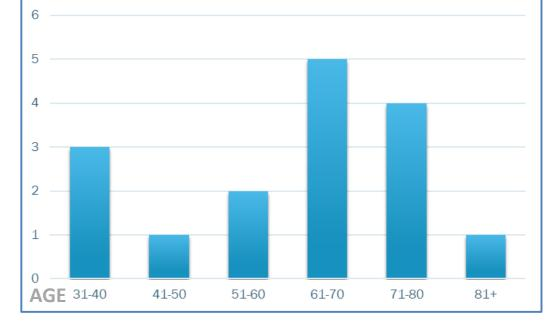

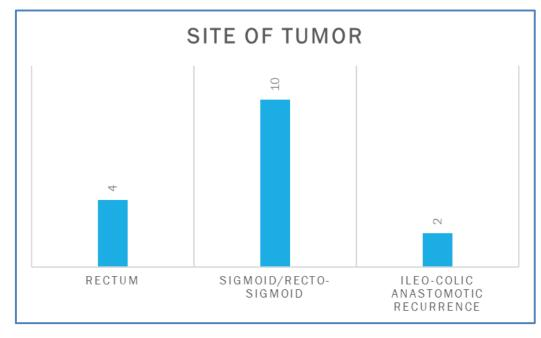

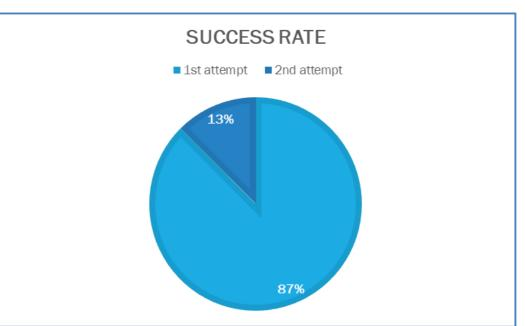

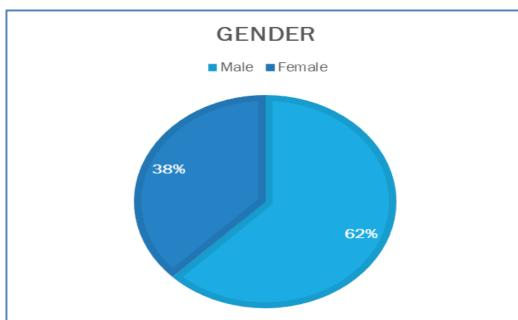



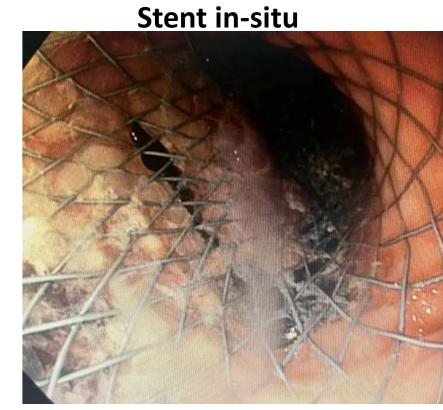

Stent on Imaging

CONCLUSION

- Colonic stenting Low risk, high success rate alternative compared to surgery.
- Shorter hospital stay and less severe complications.
- In a cohort whose life expectancy rarely exceeds 6 months,
  - This may translate as better quality of life,
  - Earlier palliative chemotherapy commencement,
  - Lower medical expenses.

I. G. Faragher, I. M. Chaitowitz, D. A. Stupart.

• While SEMS may have a lower acute complication and acute mortality rate, surgery may be associated with some better long-term outcomes.

#### REFERENCES

1.Self-expanding Metallic Stents for Relieving Malignant Colorectal Obstruction A Systematic Review Amber M. Watt, BmedSc,\* Ian G. Faragher, FRACS,† Tabatha T Griffin, PhD,\* Nicholas A. Rieger, MB, MS, FRACS,‡§ and Guy J. Maddern, PhD, FRACS\*‡

2.Self-expanding metallic stent in the treatment of colonic obstruction caused by advanced malignanciesWai Lun Law M.B., B.S. (H.K.),Kin Wah Chu M.B., B.S. (H.K.), Judy W. C. Ho M.B., B.S. (H.K.), Hiu Ming Tung M.B., B.S. (H.K.), Simon Y. K. Law M.B., B. Chir. & Kent Man Chu M.B., B.S. (H.K.)

3.Long-term results of palliative stenting or surgery for incurable obstructing colon cancer