

Beneficial Effects of Ketogenic Diet on Nonalcoholic Steatohepatitis in Obese Mice Model [†]

Anouk Charlot ^{*}, Anne-Laure Charles, Isabelle Georg, Fabienne Goupilleau, Léa Debrut, Mégane Pizzimenti, Joris Mallard, Allan Pagano, Bernard Geny and Joffrey Zoll ^{*}

¹ UR3072-CRBS, University of Strasbourg, 67000 Strasbourg, France; email@gmail.com (A.-L.C.); email@gmail.com (I.G.); email@gmail.com (F.G.); email@gmail.com (L.D.); email@gmail.com (M.P.); email@gmail.com (J.M.); email@gmail.com (A.P.); email@gmail.com (B.G.)

^{*} Correspondence: anouk.charlot@etu.unistra.fr (A.C.) ; joffrey.zoll@unistra.fr (J.Z.)

[†] Presented at the 2nd International Electronic Conference on Nutrients, 15–31 March 2022; Available online: <https://sciforum.net/conference/IECAG2021>

Abstract: Obesity is associated with a low-grade inflammation, characterized by the secretion of inflammatory mediators, that contribute to non-alcoholic fatty liver disease (NAFLD) development. Steatosis may be complicated by hepatocellular injury and liver inflammation (steatohepatitis or NASH). Ketogenic diet (KD), a high-fat and low-carbohydrate diet, seems to present anti-inflammatory properties which could reduce NAFLD development. However, the mechanisms involved in its beneficial effects remain unclear. Obesity was induced in C57/Bl6 mice ($n = 20$) by using a high-fat high-sugar diet (HFD). After 16 weeks of HFD, mice were split into 2 groups for 6 weeks: KD mice ($n = 10$) and HFD mice ($n = 10$). At the end of the 22-week protocol, we measured liver weight, hepatic lipid accumulation and inflammatory infiltrates with histological staining, and hepatic gene expression by RT-qPCR. Both HFD and KD were isocaloric and compared with a control diet (Ctrl) group of mice ($n = 10$). After 22 weeks of HFD, mice developed obesity (+82% of weight gain, $p < 0.001$) associated with an increase of weight liver (+113%, $p < 0.001$) and hepatic lipid accumulation (+158%, $p < 0.001$), compared with Ctrl. RT-qPCR revealed an increase of TNF α ($p < 0.05$), IL-1 ($p < 0.05$) and collagen 1 ($p < 0.01$) gene expression, but no changes of IL-10, TGF β and IFN γ , compared to Ctrl. Histological staining showed an important steatosis and inflammatory infiltrates. Compared to HFD, 6 weeks of KD allow to reduce the liver weight (−31%, $p < 0.01$), reduce steatosis and ballooning hepatocytes, and decreased IL-6 ($p < 0.05$) and collagen 1 ($p < 0.05$) gene expression. But KD had no effect on IL-1, TNF α , IFN γ , IL-10 gene expression, compared to HFD. These results suggest that in a context of hypercaloric diet and NAFLD development, replacing sugar by lipid efficient to prevent the onset of NASH at least partly due to a reduction of lipid accumulation and hepatocellular injuries.

Keywords: obesity; NASH; Ketogenic Diet

Citation: Charlot, A.; Charles, A.-L.; Georg, I.; Goupilleau, F.; Debrut, L.; Pizzimenti, M.; Mallard, J.; Pagano, A.; Geny, B.; Zoll, J. Beneficial Effects of Ketogenic Diet on Nonalcoholic Steatohepatitis in Obese Mice Model. *Proceedings* **2022**, *69*, x. <https://doi.org/10.3390/xxxxx>

Academic Editor: Nick Bellissimo

Received: 21 February 2022

Accepted: 22 February 2022

Published: 14 March 2022

Publisher's Note: MDPI stays neutral with regard to jurisdictional claims in published maps and institutional affiliations.



Copyright: © 2022 by the authors. Submitted for possible open access publication under the terms and conditions of the Creative Commons Attribution (CC BY) license (<https://creativecommons.org/licenses/by/4.0/>).

1. Introduction

Obesity, defined By the World Health Organization as “an abnormal or excessive fat accumulation that may impair health”, is a major societal concern of the 21th century [1]. In 2018, the obesity prevalence reached 42.4% in the United States [2]. Obesity is associated with a high risk of metabolic comorbidities, particularly the development of non-alcoholic fatty liver disease (NAFLD) [3]. The increase of weight gain induces the accumulation of subcutaneous, abdominal, and hepatic fat. The excessive expansion of visceral fat alters adipose tissue histology and function, inducing the secretion of inflammatory cytokines as IL6, IL1b or TNF α [4]. In the liver, fat disposition and inflammatory cytokines is responsible for the development of NAFLD and its evolution into Nonalcoholic Steatohepatitis (NASH), characterized by the presence of steatosis and fibrosis. Finally, it can

evolve to cirrhosis or liver cancer [5]. To reduce obesity and prevent the complication development, the general health-care guidelines recommend lifestyle modifications, with changes in food behavior and an increase of physical activity [6]. The principal goal of these recommendations is inducing weight loss to reduce the risk of complication development. Indeed, Koutoukidis and al. demonstrated that weight loss interventions were statistically significantly associated with improvements in NAFLD biomarkers [7]. Dietary approaches have become increasingly widespread to lose weight. One of them, the Ketogenic Diet (KD), a high-fat, adequate-protein, and low-carbohydrate diet, seems to be a promising strategy to prevent obesity complication development. Rodent studies showed that KD decreased weight gain and improved glucose tolerance in mouse model [8,9]. In clinical trials, the use of a KD in obese patients decreased weight gain and blood glucose levels [10,11]. KD also decreased liver enzyme levels which are liver injury indicators and are used as a biomarker of NAFLD prediction [12]. However, the mechanisms involved in its beneficial effects remain unclear, particularly for NASH development. This study aims to evaluate the effect of 6-week Ketogenic but isocaloric Diet on NASH development in obese mice. Our study shows that High fat diet induces obesity and NASH, while a high caloric diet but without sugar (i.e., Ketogenic diet) reduces weight gain and prevents the transition from NAFLD to NASH, by a decrease in hepatic swelling and fibrosis.

2. Materials and Methods

2.1. Animals

All experiments were performed in accordance with the Guide for the Care and Use of Laboratory Animal experiments were approved by our local ethics committee (CRE-MEAS, agreement numbers: 2018042013495170 and 2020111316012887). The study was performed on 30 eight-week-old male C57BL/6J mice that were obtained from ENVIGO (Gannat, France) and maintained in a thermo-neutral environment of 22 ± 2 °C on a 12-h day/night cycle. Mice had ad libitum access to tap water and chow diet (consisting of 7.7% fat, 15.7% protein and 61.7% carbohydrate, Safe® Diets), high-fat high-sugar diet (consisting of 35.9% fat, 19.9% protein and 37.3% carbohydrate, Safe® Diets) or ketogenic diet (consisting of 64.4% fat, 20.9% protein and 3.8% carbohydrate, Safe® Diets), depending on their group assignment. Animals were divided into 3 groups: (1) Control (Ctrl) group, fed with a chow diet for 22 weeks ($n = 10$), (2) High fat high sugar diet (HF) group, fed with high fat high sugar diet for 22 weeks ($n = 9$) and (3) Ketogenic diet (KD) group, fed with high fat high sugar diet for 16 weeks then fed with KD for 6 weeks ($n = 9$). Body weight and food intake were measured once a week throughout the intervention until the end of experiment. HF diet and KD diet were isocaloric.

2.2. Anatomical Measurements and Histological Staining

Mice were anesthetized in a hermetic cage, ventilated with gas mixture of 4% isoflurane (Aerrane, CSP, Courmon, France) and oxygen. Liver was weighed and harvested for extemporaneous studies, snap-frozen for biochemistry or fixed in isopentane for histological analysis. Mice were euthanized by cervical dislocation and exsanguinated. Serum was separated and frozen for further analysis.

The liver tissue was frozen-fixed in OCT and sectioned at -20 °C on a cryostat microtome (10- μ m thick, Cryostar NX70). Cryosections were rehydrated in acetone for 3 s and dry at 37 °C for 1 h. Then, they were stained in Harris' hematoxylin solution for 2 min, washed in tap water for 3 min, in 1% acid alcohol for 2 s then again in tap water for 3 min. The slides were counterstained by dipping them in Eosin solution for 1 min, washed in tap water for 3 s, in 80% ethanol, in 100% ethanol and finally mounted in aqueous medium with Permount medium.

2.3. RNA Isolation, Reverse Transcription, and Real-Time Quantitative PCR

Gene expression was measured by real-time quantitative PCR. Total liver RNA was isolated using MagMAX™ mirVana™ Total RNA Isolation Kit (Applied Biosystems™, Foster City, CA, USA) with the Kingfisher Duo Prime (Fisher Scientific, Waltham, MA, USA) and was stored at -80°C. Quantity and purity were assed with Qubit™ RNA Broad Range (BR) and Integrity Quality (IQ) assay kits (Invitrogen™, Carlsbad, CA, USA) using the Invitrogen Qubit 4 Fluorometer (Invitrogen™, Carlsbad, CA, USA). cDNA was synthesized from 1 µg of total liver RNA with Maxima™ H Minus cDNA Synthesis Master Mix (Fisher Scientific, Waltham, MA, USA). Real-time PCR was performed in duplicate in a total reaction volume of 15 µL using either PowerTrack™ SYBR Green Master Mix (Applied Biosystems, Foster City, CA, USA) with primers described in Table 1 and measured in automated QuantStudio 3 Real-Time PCR System (Applied Biosystems™, Foster City, CA, USA). Linear ranges and optimal RNA concentrations for each primer set were previously determined. Each primer sets were designed to span an exon/exon junction to minimize amplification of genomic DNA and obtained from Applied Biosystems. HPRT gene was used as housekeeping gene.

Table 1. Primers for liver qPCR.

Forward Primer	Reverse Primer
GTTGGATACAGGCCAGACTTTGTTG	GATTCAACTTGCGCTCATCTTAGGC
TGGTACTCCAGAAGACCAGAG	AACGATGATGCACTTGCAGA
AGTTGACGGACCCCAAAG	AGCTGGATGCTCTCATCAGG
ATGGCCCAGACCCTCAC	TTGCTACGACGTGGGCTACA
GGCCCAGAAATCAAGGAGCA	AGACACCTTGGTCTTGGAGCTTAT
ACGTGGAAATCAACGGGATCA	GTTGGTATCCAGGGCTCTCC
TCATCGTGGCTTCTCTGGTC	GACCGTTGAGTCCGCTCTTTG

2.4. Statistical Analysis

Data shown are means ± SEM. Normal distribution of data was verified with a Shapiro-Wilk test and parametric statistical tests were used throughout. Comparisons were made with a One-way ANOVA and uncorrected Fisher’s LSD test for post-hoc testing was used to explore significant differences between groups, using GraphPad 8® (GraphPad Software, Inc., San Diego, CA, USA). Statistical significance is shown as * $p < 0.05$, ** $p < 0.01$ and *** $p < 0.001$.

3. Results

3.1. Ketogenic Diet Decreases Weight Gain

The mice placed with HF diet presented an important weight gain, compared to the mice placed with chow diet (Figure 1). After 16 weeks of HF diet, mice had a significant weight gain, compared to Ctrl group. This result showed, as expected, the development of obesity induced by HF diet.

The HF diet group continued to gain weight, reaching final body weights of 45.75 ± 1.77 g after 22 weeks (+82% of weight gain ($p < 0.001$, compared to Ctrl)). The cohort of HF diet fed animals transitioned to the KD, stopped their weight gain. At 16 weeks, these mice had a body weight of 43.04 ± 1.42 g while at 22 weeks mice reached a final body weight of 41.04 ± 1.88 g. KD mice final body weight was lower compared to HF mice ($p < 0.05$)

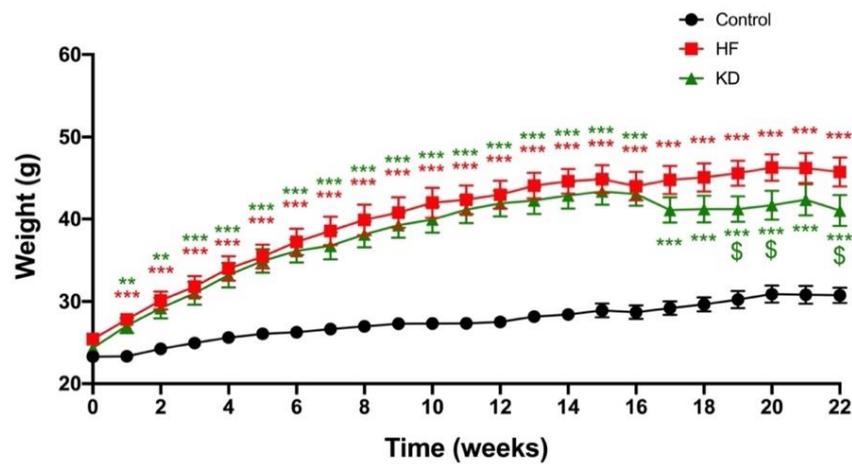

Figure 1. Effect of KD on dietary-induced obesity. Animals were switched to KD after 16 weeks of HF diet. Graph shows mean \pm SEM. ** = $p < 0.01$ and *** $p < 0.001$ compared to Control mice by One-way ANOVA; \$ = $p < 0.05$, compared to HF diet mice by One-way ANOVA.

3.2. Ketogenic Diet Decreases Liver Weight Gain

After 22 weeks of HF diet, mice doubled their liver weight, compared to control ($2.496 \text{ g} \pm 0.3138 \text{ g}$ in HF group versus $1.169 \pm 0.08 \text{ g}$ in Ctrl group, $p < 0,001$) (Figure 2A). During the dissection, HF livers presented a yellow color and a hepatomegaly, suggesting the presence of NASH based on liver appearance [13] (Figure 2B). The histological staining with Hematoxylin and Eosin coloration (Figure 2 C) showed a major steatosis, a ballooning degeneration, and the presence of lobular inflammation. KD mice livers appeared tan and smaller than the HF diet livers. The weight confirmed this observation, showing a significant difference of -0.791 g between the two groups ($p < 0.05$) (Figure 2B). KD weight livers were not significantly different from Ctrl (Figure 2A).

Histological findings revealed an important reduction of steatosis, with less ballooning degeneration but still the presence of inflammatory infiltrates.

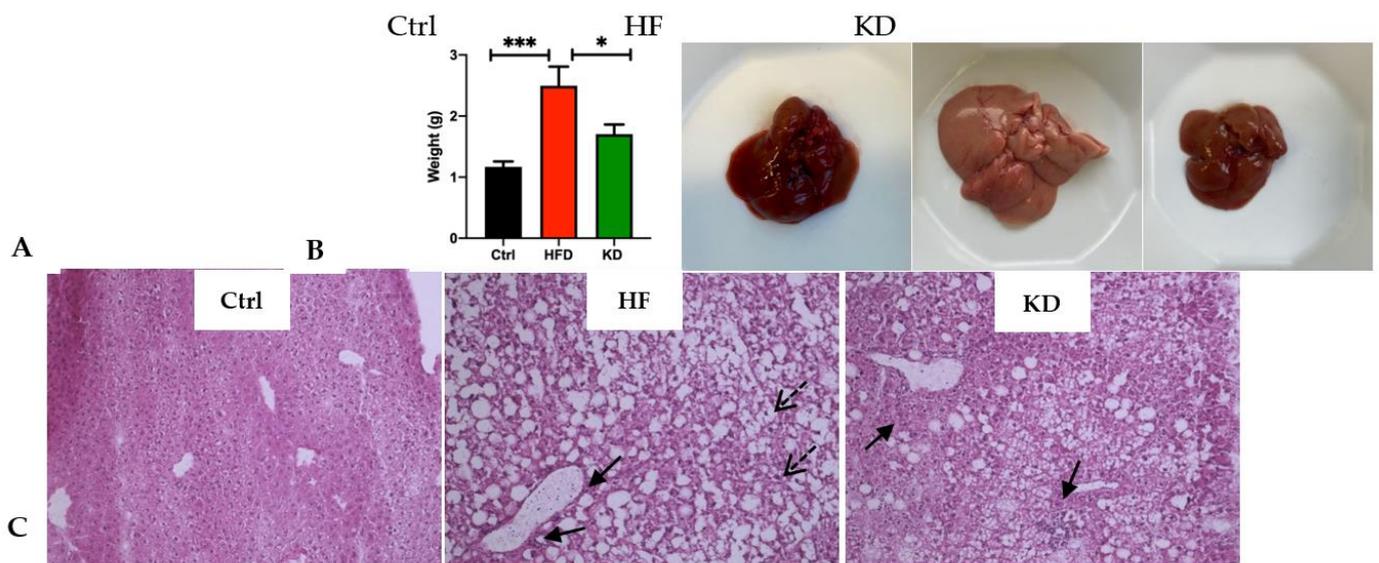

Figure 2. Effects of KD on liver. KD decreases liver final weight (A), prevents from hepatomegaly (B) and reduce and steatohepatitis (C). Black arrows point lobular inflammation; dotted-line arrows point hepatocellular ballooning. Graph shows mean \pm SEM. * = $p < 0.05$, and *** $p < 0.001$ by One-way ANOVA.

3.3. Ketogenic Diet Decreases Collagen-1 and IL6 Genes Expression but Had No Effect on the Other Cytokines

The analyze of gene expression revealed that HF mice presented a significant increase of several inflammatory genes (Figure 3), particularly IL1b and TNFa ($p < 0.05$), compared to Ctrl. No changes were observed for IL6, TGFb and IL10 RNAm levels. HF mice also presented a significant increase of Collagen 1 (Col1a1) gene expression ($p < 0.01$) compared to Ctrl. KD mice showed a significant lower IL6 and Col1a1 mRNA levels compared to HF. However, KD had no effect on IL1b, TNFa, TGFb and IL10 gene expression.

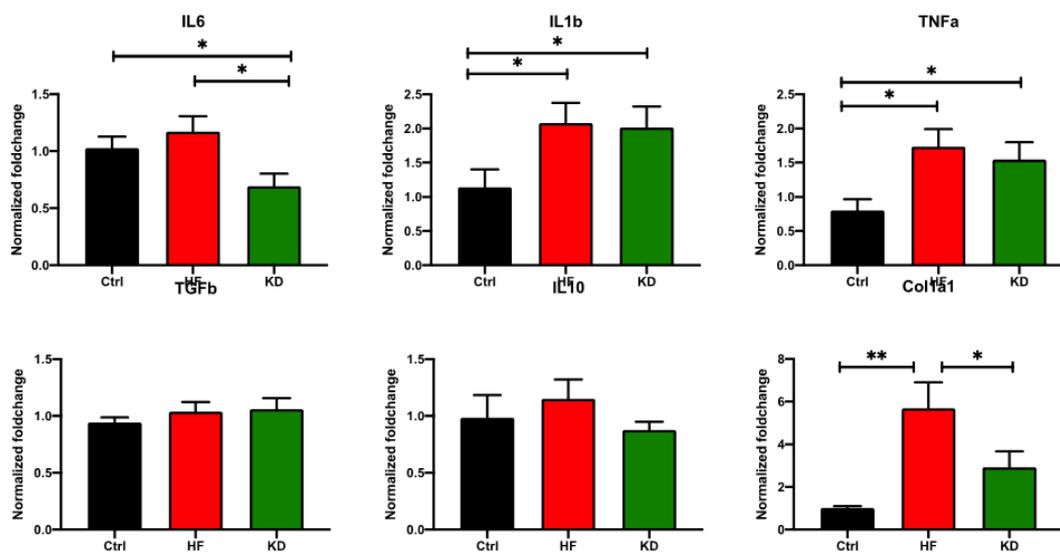

Figure 3. Effects of KD on inflammatory (IL6, IL1b, TNFa, TGFb), anti-inflammatory (IL10) and collagen (Col1a1) genes expression. Real-time PCR was performed in duplicate. Graph shows mean \pm SEM. * = $p < 0.05$ and ** = $p < 0.01$ by One-way ANOVA.

4. Discussion

NAFLD is the most common cause of liver disease and its prevalence is increasing worldwide [14]. This pathology is associated with the presence of steatohepatitis, liver inflammation, and can progress to fibrosis [14]. Visual liver observation can reveal changes in color, size and surface component [13]. These observations were found in the HF group: livers were larger, had a higher total weight than control mice, and presented yellow spots distributed on all the tissue. The histological staining with Hematoxylin and eosin revealed a severe steatosis associated with hepatocellular ballooning and lobular inflammation. These results are according to the literature in NAFLD mice models, and confirmed the NASH diagnosis [15]. Moreover, HF mice presented a significant increase of TNFa, IL1b and collagen-1 gene expression, confirming the hepatic inflammation. IL1b and TNFa play a major role in the development of NAFLD and progression to advanced stages, by promoting inflammation and fibrosis [16], especially by inducing an increase of Col1a1 expression [17].

The main results of our study show that isocaloric KD decreases weight gain, and prevent the onset of NASH, by a decrease of liver weight, a prevention of hepatomegaly and a reduction of steatosis. First of all, this study showed that a hypercaloric diet such KD, without sugar, is efficient to reduce the weight gain, which is beneficial for the mice, according to guideline recommendation for obesity care [6]. Indeed, weight loss is associated with a decrease of complication risk development. For NAFLD management, recent guideline updates according to recommend a lifestyle intervention based on weight loss and dietary approaches rather than drugs [18]. Our results show in a very interesting way

that KD diet reduces steatosis and ballooning hepatocytes. This positive effect can be explained in different ways. The first is that the decrease in body weight can directly be the cause of the decrease in steatosis [19]. Secondly, it is known that the KD diet leads to a reprogramming of hepatic metabolism by orienting it towards the oxidation of lipids and a reduction in its storage (catabolic effect). Finally, KD mice presented a decrease of Col1a1, suggesting an anti-fibrotic effect of the diet, mediated by the decrease of steatosis and hepatic swelling. Indeed, the hepatic injuries, as ballooning and steatosis, promote hepatic stress, that contributes to fibrosis [20]. The results of KD on inflammation are mixed. Hepatic IL-6 production also play an important role in NAFLD development, so its decrease could be benefic to reduce NAFLD progression [21]. Nevertheless, KD did not exhibit protective effects on the other inflammatory genes and presented significant increase of IL1b and TNFa gene expression. Moreover, histological analysis revealed the presence of inflammatory infiltrates also in this group, suggesting a low effect of KD on inflammation. In the knowledge that IL1b and TNFa are critical cytokines involved in NAFLD development, it will be essential to perform more analysis to understand the KD effect in liver and NAFLD pathogenesis, that could go through hepatic protein quantification by Western blot, and plasmatic analysis of liver enzyme and circulating cytokines.

In conclusion, these results show that the concomitant intake of sugars and fat leads to the development of obesity and its complications. Carbohydrate restriction, with isocaloric KD, induces beneficial effects to prevent NAFLD development toward severe stages, by a reduction of weight gain, decrease of liver weight, steatohepatitis, and Col1a1 gene expression.

Author Contributions: Conceptualization, A.C. and J.Z.; methodology, A.L.C.; investigation, A.C., I.G., F.G., L.D., M.P., J.M. A.P.; writing—original draft preparation, A.C.; writing—review and editing, A.C and J.Z.; supervision, J.Z.; validation, B.G. All authors have read and agreed to the published version of the manuscript.

Conflicts of Interest: Research in JZ team is supported in part by funding from STEPAN company and University of Strasbourg.

References

1. World Health Organization Obesity and Overweight. Available online: <https://www.who.int/news-room/fact-sheets/detail/obesity-and-overweight> (accessed on 30 November 2020).
2. Hales, C.M.; Carroll, M.D.; Fryar, C.D.; Ogden, C.L. *Prevalence of Obesity and Severe Obesity Among Adults: United States, 2017–2018*; U.S. Department of Health and Human Services, Centers for Disease Control and Prevention: Washington, DC, USA, 2020;.
3. Godoy-Matos, A.F.; Silva Júnior, W.S.; Valerio, C.M. NAFLD as a Continuum: From Obesity to Metabolic Syndrome and Diabetes. *Diabetol. Metab. Syndr.* **2020**, *12*, 60. <https://doi.org/10.1186/s13098-020-00570-y>.
4. Deng, T.; Lyon, C.J.; Bergin, S.; Caligiuri, M.A.; Hsueh, W.A. Obesity, Inflammation, and Cancer. *Annu. Rev. Pathol. Mech. Dis.* **2016**, *11*, 421–449. <https://doi.org/10.1146/annurev-pathol-012615-044359>.
5. Friedman, S.L.; Neuschwander-Tetri, B.A.; Rinella, M.; Sanyal, A.J. Mechanisms of NAFLD Development and Therapeutic Strategies. *Nat. Med.* **2018**, *24*, 908–922. <https://doi.org/10.1038/s41591-018-0104-9>.
6. Ryan, D.H. Guidelines for Obesity Management. *Endocrinol. Metab. Clin. N. Am.* **2016**, *45*, 501–510. <https://doi.org/10.1016/j.ecl.2016.04.003>.
7. Koutoukidis, D.A.; Astbury, N.M.; Tudor, K.E.; Morris, E.; Henry, J.A.; Noreik, M.; Jebb, S.A.; Aveyard, P. Association of Weight Loss Interventions With Changes in Biomarkers of Nonalcoholic Fatty Liver Disease: A Systematic Review and Meta-Analysis. *JAMA Intern. Med.* **2019**, *179*, 1262. <https://doi.org/10.1001/jamainternmed.2019.2248>.
8. Kennedy, A.R.; Pissios, P.; Otu, H.; Xue, B.; Asakura, K.; Furukawa, N.; Marino, F.E.; Liu, F.-F.; Kahn, B.B.; Libermann, T.A.; et al. A High-Fat, Ketogenic Diet Induces a Unique Metabolic State in Mice. *Am. J. Physiol.-Endocrinol. Metab.* **2007**, *292*, E1724–E1739. <https://doi.org/10.1152/ajpendo.00717.2006>.
9. Badman, M.K.; Kennedy, A.R.; Adams, A.C.; Pissios, P.; Maratos-Flier, E. A Very Low Carbohydrate Ketogenic Diet Improves Glucose Tolerance in *Ob/Ob* Mice Independently of Weight Loss. *Am. J. Physiol.-Endocrinol. Metab.* **2009**, *297*, E1197–E1204. <https://doi.org/10.1152/ajpendo.00357.2009>.
10. McKenzie, A.L.; Hallberg, S.J.; Creighton, B.C.; Volk, B.M.; Link, T.M.; Abner, M.K.; Glon, R.M.; McCarter, J.P.; Volek, J.S.; Phinney, S.D. A Novel Intervention Including Individualized Nutritional Recommendations Reduces Hemoglobin A1c Level, Medication Use, and Weight in Type 2 Diabetes. *JMIR Diabetes* **2017**, *2*, e5. <https://doi.org/10.2196/diabetes.6981>.

11. Hallberg, S.J.; McKenzie, A.L.; Williams, P.T.; Bhanpuri, N.H.; Peters, A.L.; Campbell, W.W.; Hazbun, T.L.; Volk, B.M.; McCarter, J.P.; Phinney, S.D.; et al. Effectiveness and Safety of a Novel Care Model for the Management of Type 2 Diabetes at 1 Year: An Open-Label, Non-Randomized, Controlled Study. *Diabetes Ther.* **2018**, *9*, 583–612. <https://doi.org/10.1007/s13300-018-0373-9>.
12. Schiavo, L.; Pilone, V.; Rossetti, G.; Barbarisi, A.; Cesaretti, M.; Iannelli, A. A 4-Week Preoperative Ketogenic Micronutrient-Enriched Diet Is Effective in Reducing Body Weight, Left Hepatic Lobe Volume, and Micronutrient Deficiencies in Patients Undergoing Bariatric Surgery: A Prospective Pilot Study. *Obes. Surg.* **2018**, *28*, 2215–2224. <https://doi.org/10.1007/s11695-018-3145-8>.
13. Ooi, G.J.; Burton, P.R.; Earnest, A.; Laurie, C.; Kemp, W.W.; Nottle, P.D.; McLean, C.A.; Roberts, S.K.; Brown, W.A. Visual Liver Score to Stratify Non-Alcoholic Steatohepatitis Risk and Determine Selective Intraoperative Liver Biopsy in Obesity. *Obes. Surg.* **2018**, *28*, 427–436. <https://doi.org/10.1007/s11695-017-2859-3>.
14. Spengler, E.K.; Loomba, R. Recommendations for Diagnosis, Referral for Liver Biopsy, and Treatment of NAFLD and NASH. *Mayo Clin. Proc.* **2015**, *90*, 1233–1246. <https://doi.org/10.1016/j.mayocp.2015.06.013>.
15. Sanches, S.C.L.; Ramalho, L.N.Z.; Augusto, M.J.; da Silva, D.M.; Ramalho, F.S. Nonalcoholic Steatohepatitis: A Search for Factual Animal Models. *Biomed. Res. Int.* **2015**, *2015*, 574832. <https://doi.org/10.1155/2015/574832>.
16. Kakino, S.; Ohki, T.; Nakayama, H.; Yuan, X.; Otabe, S.; Hashinaga, T.; Wada, N.; Kurita, Y.; Tanaka, K.; Hara, K.; et al. Pivotal Role of TNF- α in the Development and Progression of Nonalcoholic Fatty Liver Disease in a Murine Model. *Horm. Metab. Res.* **2018**, *50*, 80–87. <https://doi.org/10.1055/s-0043-118666>.
17. Wree, A.; McGeough, M.D.; Peña, C.A.; Schlattjan, M.; Li, H.; Inzaugarat, M.E.; Messer, K.; Canbay, A.; Hoffman, H.M.; Feldstein, A.E. NLRP3 Inflammasome Activation Is Required for Fibrosis Development in NAFLD. *J. Mol. Med. (Berl.)* **2014**, *92*, 1069–1082. <https://doi.org/10.1007/s00109-014-1170-1>.
18. Ando, Y.; Jou, J.H. Nonalcoholic Fatty Liver Disease and Recent Guideline Updates. *Clin. Liver Dis.* **2021**, *17*, 23–28. <https://doi.org/10.1002/cld.1045>.
19. Ding, Z.-M.; Xiao, Y.; Wu, X.; Zou, H.; Yang, S.; Shen, Y.; Xu, J.; Workman, H.C.; Osborne, A.L.; Hua, H. Progression and Regression of Hepatic Lesions in a Mouse Model of NASH Induced by Dietary Intervention and Its Implications in Pharmacotherapy. *Front. Pharmacol.* **2018**, *9*, 410.
20. Schwabe, R.F.; Tabas, I.; Pajvani, U.B. Mechanisms of Fibrosis Development in NASH. *Gastroenterology* **2020**, *158*, 1913–1928. <https://doi.org/10.1053/j.gastro.2019.11.311>.
21. Mohamed, K.A.; Mohamed, E.E.; Ahmed, D.M.; Sayed, M.A.; Hussien, A.R. A Study of Interleukin 6 as a Predictive Biomarker for Development of Nonalcoholic Steatohepatitis in Patients with Nonalcoholic Fatty Liver Disease. *QJM Int. J. Med.* **2020**, *113*, hcaa052.048. <https://doi.org/10.1093/qjmed/hcaa052.048>.